# Acne Keloidalis Nuchae

# Pearls



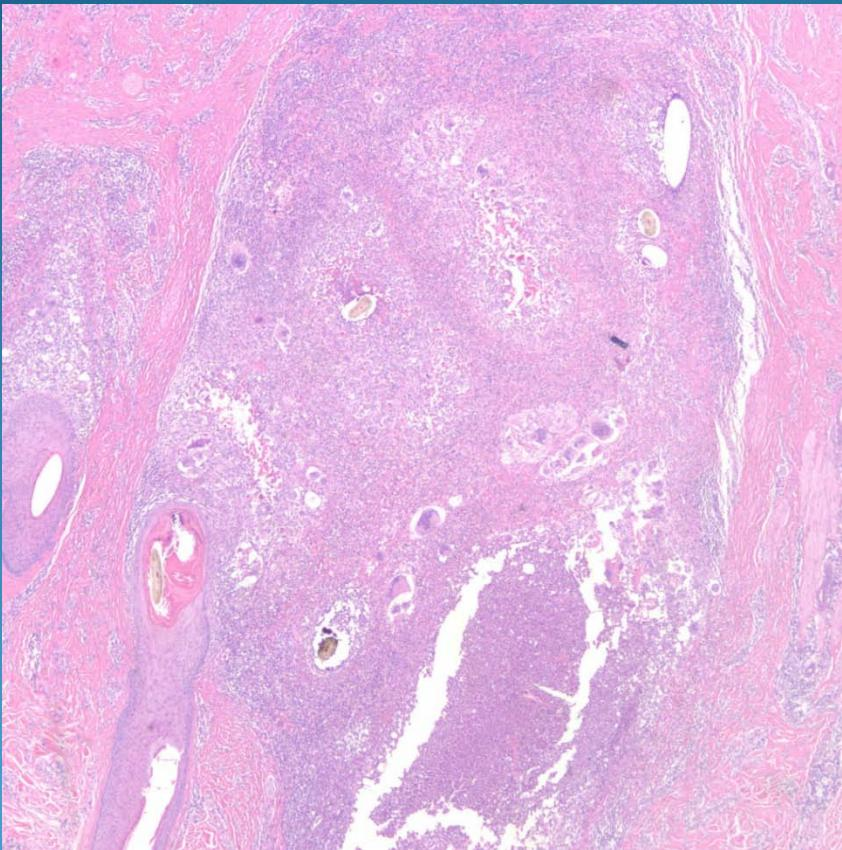

- Scar with a ruptured folliculitis and foreign body giant cell reaction
- Clinical-pathologic correlation